# Non-contrast MRI is effective in monitoring multiple sclerosis patients

12 March 2019



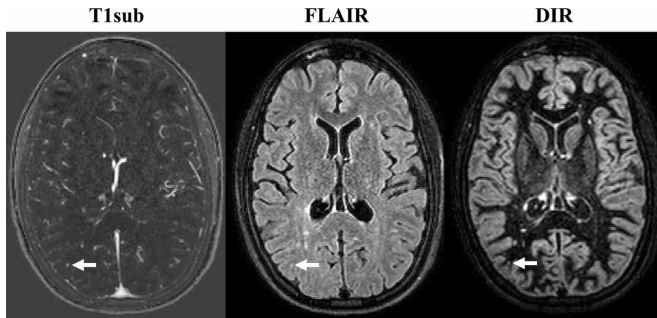

Images were obtained with subtraction of unenhanced T1-weighted MR image from contrast-enhanced MR image (T1sub), fluid-attenuated inversion recovery (FLAIR), and double inversion recovery (DIR). The new lesion (arrow), a small, subcortical lesion in right parietal lobe, is seen only on contrast-enhanced image; it was overlooked on DIR and FLAIR images. Note that there are several other new or enlarged lesions that can be seen on nonenhanced images. Credit: Radiological Society of North America

Brain MRI without contrast agent is just as effective as the contrast-enhanced approach for monitoring disease progression in patients with multiple sclerosis (MS), according to a new study in the journal *Radiology*. The findings support the possibility that contrast enhancement can be omitted from routine follow-up scans.

MS is a disease in which the [immune system](#) attacks the body's central nervous system, including the brain and spinal cord. This can lead to vision problems, numbness and a host of other symptoms. Damaged areas of the brain develop scar tissue, or [lesions](#), that are visible on MRI.

MRI with the administration of gadolinium-based contrast material is widely considered obligatory for follow-up scans of patients with MS. Gadolinium, a [heavy metal](#), enhances the images and helps provide important diagnostic information, but it

leads to both prolonged scan times and increased costs. There is also evidence that some of the metal remains in the body after contrast administration, although the long-term clinical impact of these deposits is unclear.

"These factors warrant evaluation of strategies for reducing or omitting contrast agent, especially in MS patients who often accumulate a high number of MRI scans over their lifetimes," said study senior author Benedikt Wiestler, M.D., from the Technische Universität München in Munich, Germany.



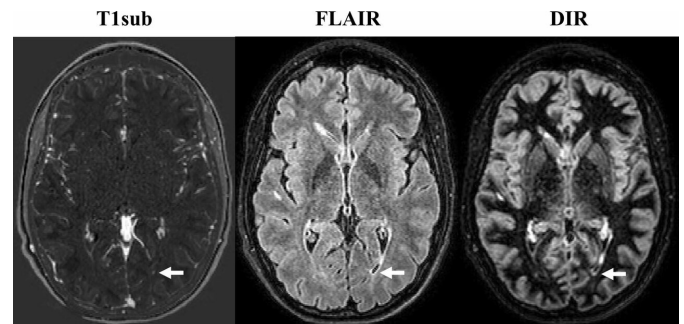

Images were obtained with subtraction of unenhanced T1-weighted MR image from contrast-enhanced MR image (T1sub), fluid-attenuated inversion recovery (FLAIR), and double inversion recovery (DIR). The new lesion (arrow), a small left periventricular lesion, is seen only on contrast-enhanced image; it was overlooked on DIR and FLAIR images. Note that there are several other new or enlarged lesions that are readily seen on nonenhanced images. Credit: Radiological Society of North America

Advances in non-contrast MRI image acquisition and post-processing technology, along with the increasing availability of powerful 3T MRI machines, have raised the possibility that non-enhanced scans could have a role in MS follow-up imaging.

To learn more, Dr. Wiestler and colleagues used MRI to assess new or enlarged lesions in 359 patients with MS. Of 507 follow-up scans, 264 showed interval progression, defined by as at least one new or unequivocally enlarged lesion on follow-up MRI scans. There were a total of 1,992 new or enlarged lesions. With 3T MRI, the assessment of interval progression did not differ significantly between the contrast-enhanced and non-enhanced images.

"In over 500 follow-up scans, we missed only four of 1,992 new or enlarged lesions," Dr. Wiestler said. "Importantly, we did not miss disease activity in the non-enhanced scans in a single follow-up scan."

This combination of 3-D sequences and subtraction techniques is key to improving sensitivity for detecting newly occurred lesions, Dr. Wiestler said.

"Several vendors have made tools for generating subtraction images commercially available," he said. "Implementing such tools into the routine clinical work flow will help to make the use of contrast agent dispensable in routine follow-up imaging of MS patients."

**More information:** "Accuracy of Unenhanced MRI in the Detection of New Brain Lesions in Multiple Sclerosis," *Radiology*, 2019.

Provided by Radiological Society of North America



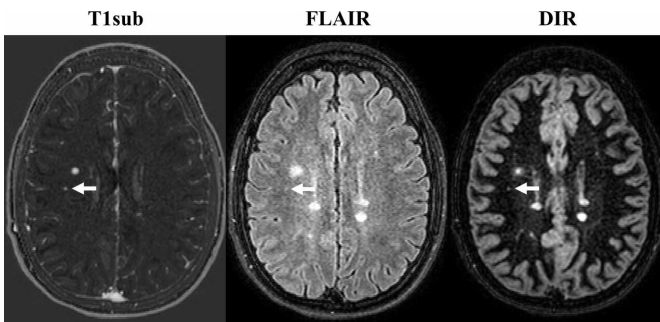

Images were obtained with subtraction of unenhanced T1-weighted MR image from contrast-enhanced MR image (T1sub), fluid-attenuated inversion recovery (FLAIR), and double inversion recovery (DIR). The new lesion, a small subcortical lesion in right frontal lobe, was detected only on contrast-enhanced image; it was overlooked on DIR and FLAIR images. Note that there are several other new or enlarged lesions readily seen on nonenhanced images. Credit: Radiological Society of North America

Dr. Wiestler credited an image subtraction pipeline developed and researched at his facility for the powerful sensitivity of the non-contrast MRI in detecting newly occurring lesions. The approach combines 3-D MRI and subtraction techniques, which cancel out unchanged areas in the follow-up image, substantially improving visualization of new or enlarging white matter lesions.

APA citation: Non-contrast MRI is effective in monitoring multiple sclerosis patients (2019, March 12) retrieved 6 October 2022 from <https://medicalxpress.com/news/2019-03-non-contrast-mri-effective-multiple-sclerosis.html>

*This document is subject to copyright. Apart from any fair dealing for the purpose of private study or research, no part may be reproduced without the written permission. The content is provided for information purposes only.*